

The Journal of Anatomical Sciences

Email: anatomicaljournal@gmail.com

J. Anat Sci 14(1)

Moringa oleifera Ameliorates Chlorpyrifos -Induced Hippocampal Region —Histoarchitectural Changes in Wistar rat

^{1,4}Onimisi BO, ¹Zagga AD, ²Okolo RU, ³Abubakar MS, ^{4*}Oderinde GP, ¹Usman Z, ⁵Akor J, ¹Ahmed AM and ⁶Idris SB

¹Department of Anatomy, Usmanu Danfodiyo University Sokoto (UDUS), Nigeria
²Department of Human Anatomy, University of Abuja
³Department of Veterinary Pathology, UDUS
⁴Department of Human Anatomy, Ahmadu Bello University, Zaria.
⁵Family Medicine Unit, UDUS Teaching Hospital, Sokoto.
⁶Department of Veterinary Pharmacology and Toxicology, UDUS **Corresponding Author:** odhedheji500@gmail.com; 08114495099

E-email: bimohammed.ana@buk.edu.ng

ABSTRACT

Intensive use of Chlorpyrifos (CPF) especially in developing countries for crop protection and improve yield has been reported to cause neurodegenerative diseases in animal models and humans. Therefore, there is a need to assess the phytotherapeutic potentials of Moringa *oleifera* in CPF-induced neurotoxicity. This study was conducted to evaluate the ameliorative efficacy of ethanol leaf extract of Moringa oleifera (EEM) on CPF -induced hippocampal and dentate gyrus neurotoxicity using histological methods. Thirty Wistar rats were categorized into five (5) groups with six rats in each group. The control group received Soya oil (2 ml/kg), another group received EEM (200 mg/kg), another group administered CPF (52.6 mg/kg), and two other groups were administered CPF (52.6 mg/kg) and subsequently treated with EEM (200 mg/kg) and Vitamin C (100 mg/kg), respectively. Treatments were via the oral route and lasted for fourteen days, while CPF administration was once on the first day of experimentation. On day 15, rat brains were harvested and fixed in Bouin's fluid, and histological assessment was conducted using Hematoxylin and Eosin (H&E) stains for routine histological analysis. Histopathological examination revealed normal histological architecture of neurons in the control and EEM groups, while CPF (52.6 mg/kg) group revealed distorted histoarchitecture of the hippocampal and dentate gyrus regions. While CPF (52.6 mg/kg) + EEM (200 mg/kg) group showed improved histoarchitecture. In conclusion, ethanol leaf extract of Moringa oleifera possesses potential neuroprotective properties against chlorpyrifos-triggered neurodegenerative changes in the hippocampal and dentate gyrus regions of Wistar rats.

Keywords: Oxidative stress, Histoarchitecture, Pyknosis and Chromatolysis.

INTRODUCTION

Exposure to environmental pollution and substances including chemicals, heavy metals, herbicides and pesticides have been reported to have adverse effects on the health status and normal brain functioning of humans and animals^{1,2,3}. Pesticides are a diverse group of chemicals designed for the prevention and elimination of destructive fungi^{4,5}. insects, rodents and plants, Intensive use of pesticides has been reported to have serious environmental problems due biodegradability^{5,6}. slow to their (CPF), a broad-spectrum Chlorpyrifos organophosphate insecticide, is one of the most used organophosphate insecticides in domestic and industrial applications all over the world⁷.

There are reports associating CPF with endocrine disruption, cardiovascular diseases and neurological disease conditions^{8,9,10}. Exposure to CPF is mainly through inhalation, dermal absorption or ingestion of residues in the diet¹¹. The neurotoxic pathophysiology of CPF is via acetylcholinesterase (AChE) inhibition at cholinergic synapses and neuromuscular junctions¹² resulting in cholinergic toxicity with nicotinic and muscarinic effects¹³. Additionally, CPF has been reported to induce oxidative stress in rodents^{14,15}. An epidemiology study reveals performance impairment in a neurobehavioral study among fifty-seven CPF applicators for the cotton crop¹⁶. Neurological studies in rodents have identified the hippocampal region as a target for the neurotoxic effects of CPF exposure^{17,18,19}.

Oxidative stress is a mechanism of CPF neurotoxicity and its main target is the *The Journal of Anatomical Sciences 2023 Vol. 14 No. 1*

hippocampus which is one of the most vulnerable brain regions to oxidative damage 20,21,22 . The hippocampus is a complex brain structure embedded deep in the temporal lobe of the cerebral cortex, it has a major role in learning and memory, spatial navigation, emotional behaviour and the regulation of hypothalamic functions^{23,24}. Cornu ammoni (CA: CA1, CA2, CA3) and dentate gyrus are the two major divisions of the hippocampal formation. These parts are separated by the hippocampal sulcus and curve into each other²⁵. Alteration in the basic structure of the hippocampus as a result of exposure to potential neurotoxicants such as CPF had been linked to neurological and psychiatric disorders including Alzheimer's disease (AD), epilepsy and, Parkinson's disease $(PD)^{25,26}$.

Moringa oleifera is one of the most commonly researched medicinal plants because of its pharmacological properties beneficial to human health. Moringa is reported to provide seven times more vitamin C than oranges, ten times more vitamin A than carrots, seventeen times more calcium than milk, nine times more protein than yoghurt, fifteen times more potassium than bananas and twenty-five times more than spinach²⁷. The potential neuroprotective properties of M. oleifera had been connected to its antioxidant activities^{28,29}. The neurotoxic effects of CPF exposure are moderately established in animal models. There is a need to assess the phytotherapeutic potentials of this plant, M. oleifera, in CPF-induced neurotoxicity. This study. therefore. assessed the neurotherapeutic properties of M. oleifera on CPF-induced hippocampal and dentate gyrus histoarchitectural distortion in rats.

MATERIALS AND METHODS

Plant Materials: *Moringa oleifera* leaves were collected from a Local Market in Sokoto, Sokoto State, Nigeria, and provided with a Voucher Specimen Number: UDUH/ANS/0225 after identification in the Herbarium Unity, Botany Department, Faculty of Biological Sciences, Usman Danfodiyo University Sokoto (UDUS), Sokoto, Nigeria. The maceration method described by Sidhuraju and Becker,^[30] for the extraction of ethanol leaves extract of *M. oleifera* (EEM) was adopted.

Experimental Animal: Thirty (30)apparently healthy male Wistar rats (180 to 200 g) were procured from the Animal Department Biochemistry, House. of Faculty of Sciences, UDUS, Sokoto. The rats were housed in wired cages, before the commencement of the study, and the rats were allowed to acclimatize for two weeks. The housing was according to standard laboratory conditions, light and dark cycles of 12 hrs provided and fed, rat chow and water ad libitum.

CHEMICALS AND DRUGS

Chlorpyrifos (CPF): Commercial grade CPF (liquid, 20% EC, Termicot®, Sabero Organics, Gujarat limited, India) was obtained from a certified agrochemical store in Sokoto, and used as a neurotoxin in this study. It was prepared by reconstituting in soya oil (Grand Cereals and Oil Mills Ltd., Jos, Nigeria).

Vitamin C: Ascorbic acid (Vitamin C) tablets were obtained and used as a reference drug to evaluate the therapeutic property of EEM. The product is manufactured by Emzor Pharmaceutical Industries Ltd, Lagos, Nigeria.

Ketamine: Ketamine (Ketamine Hydrochloride injection USP, 50 mg/ml) was obtained and used for anaesthesia. The product is manufactured by Swiss Parenteral PVT Ltd, Gujarat, India.

Experimental Design: Thirty Wistar rats were categorized into five (5) groups with six rats in each group. The control group was administered Soya oil (2 ml/kg), another group was administered EEM (200 mg/kg), another group administered CPF (52.6 mg/kg), and two other groups were administered CPF (52.6 mg/kg) and subsequently treated with EEM (200 mg/kg) and Vitamin C (100 mg/kg), respectively. Treatments were via the oral route and lasted for fourteen days, while CPF administration was once on the first day of experimentation.

At the end of the experiment, the rats were euthanised using Ketamine (75 kg/mg $i.p^{31}$) anaesthesia, and the rats were decapitated and skulls dissected to remove the brain. Harvested brains were fixed in Bouin's fluid for histological processing.

Histological Studies: Fixed brain samples processed using histological were techniques by making sagittal sections to target the hippocampus. The hippocampal regions: dentate gyrus, CA3, CA2, and CA1 were primarily examined under a light microscope (Optical Microscope; HM-LUX, Leitz Wentzler, Germany). Histological sections stained paraffin were with Haematoxylin and Eosin (H&E) stains for demonstration of histoarchitecture in the Histopathology Laboratory, Usman Danfodiyo University Teaching Hospital,

Sokoto, Nigeria. Microscopy and micrography (using a digital microscopic camera, MA 500 AmScope®, USA) were conducted in the Microscopy and Stereology Research Laboratory, Department of Human Anatomy, Ahmadu Bello University, Zaria, Nigeria.

RESULTS

In this study, histology examination of the hippocampal regions (dentate gyrus, CA3, CA2, CA1) of Wistar rats were examined and the following features were observed:

The dentate gyrus of the control showed normal histoarchitectural features with welldefined pyramidal neurons and granule cell layer. Relative to the control, the section of the EEM (200 mg/kg)-treated group revealed relatively normal histoarchitectural features of the dentate gyrus, while the CPF mg/kg)-treated group showed (52.6)neurodegenerative changes as histoarchitectural distortion: pyknotic neuron, chromatolysis. CPF (52.6 mg/kg)and EEM (200 mg/kg)- treated group showed mild distortion of the histoarchitectural vacuolation as when compared to the control, also the CPF (52.6 mg/kg)- and Vitamin C (100 mg/kg)-treated group showed distortion of the histoarchitectural features of the Dentate gyrus as vacuolation and chromatolysis.

Section of the hippocampal CA3 region of the control group showed normal histoarchitectural features with wellpreserved pyramidal neurons. The CA3 region of the EEM (200 mg/kg)-treated group also revealed relatively normal histoarchitectural features when compared with the control while CPF (52.6 mg/kg)- treated group revealed severe distortion of the histoarchitectural features as pyknotic neurons and perinuclear vacuolation. The CPF (52.6 mg/kg)- and EEM (200 mg/kg), and CPF (52.6 mg/kg)- and Vitamin C (100 mg/kg)-treated groups showed slight histoarchitectural distortion as perinuclear vacuolation when compared with the control.

CA2 region of the hippocampus in the revealed control group normal histoarchitectural features with wellpreserved pyramidal neurons, also, relative to the control there were relatively normal histoarchitectural features in the EEM (200 mg/kg)-treated group. CPF (52.6 mg/kg)treated group revealed severe histoarchitectural distortion as pyknotic neurons, chromatolysis and perinuclear vacuolation. CPF (52.6 mg/kg)- and EEM (200)mg/kg)-treated group showed relatively normal histoarchitectural features of the CA2 region while CPF (52.6 mg/kg)and Vitamin C (100 mg/kg)-treated group showed slight histoarchitectural distortion as chromatolysis

CA1 region of the hippocampus in the control group revealed normal histoarchitectural features with wellpreserved pyramidal neurons, EEM (200 mg/kg)-treated group also revealed relatively normal histoarchitectural features with well-preserved pyramidal neurons. CPF (52.6 mg/kg)-treated group showed severe histoarchitectural distortion as pyknotic neurons. chromatolysis, and perinuclear vacuolation. The CPF (52.6 mg/kg)- and EEM (200 mg/kg), and CPF (52.6 mg/kg)- and Vitamin C (100 mg/kg)treated groups showed relatively normal histoarchitectural features of the CA1.

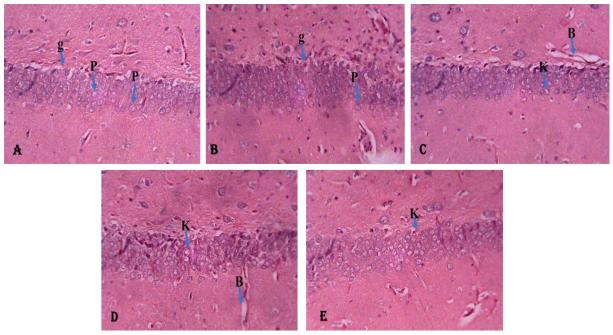

Figure 1: Micrograph of dentate gyrus of Wistar rats.

A. Control group (soya oil (2 ml/kg): P: Pyramidal neurons; g: granule cell layer. **B. EEM (200 mg/kg)**: P: Pyramidal neurons; g: granule cell layer. **C. CPF (52.6 mg/kg)**: K: Pyknotic neuron and perinuclear vacuolation; B: Blood vessel. **D. CPF (52.6 mg/kg) + EEM (200 mg/kg)**: K: Pyknotic neuron and perinuclear vacuolation; B: Blood vessel. **E. CPF (52.6 mg/kg) + Vitamin C (100 mg/kg)**: K: Pyknotic neuron and perinuclear vacuolation (x250)

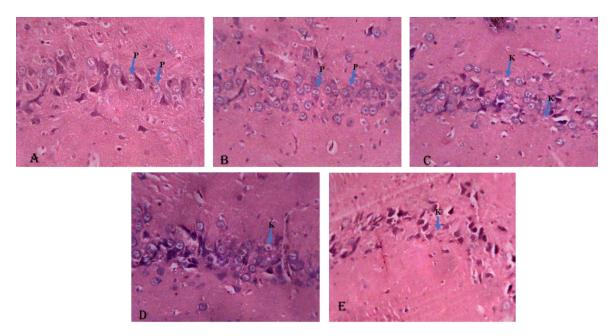

Figure 2: Micrograph of CA3 of Wistar rat

A. Control group (soya oil 2 ml/kg): P: Pyramidal neurons. B. EEM (200 mg/kg): P: Pyramidal neurons. C. CPF (52.6 mg/kg): K: Pyknotic neuron and perineuronal vacuolation; D. CPF (52.6

mg/kg) + **EEM** (200 mg/kg): K: Pyknotic neuron and perineuronal vacuolation. **E. CPF** (52.6 mg/kg) + Vitamin C (100 mg/kg): K: Pyknotic neuron and perineuronal vacuolation (x250)

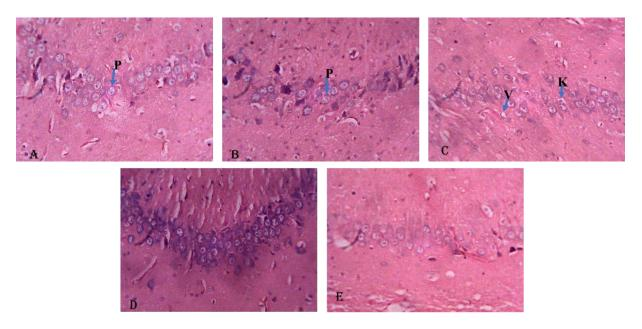

Figure 1: Micrograph of CA2 of Wistar rat.

I

A. Control group (soya oil 2 ml/kg): P: Pyramidal neurons. **B. EEM (200 mg/kg)** P: Pyramidal neurons. **C. CPF (52.6 mg/kg):** C: Pyknotic neuron; V: Pyknotic neuron and cytoplasmic Vacuolation. **D. CPF (52.6 mg/kg) + EEM (200 mg/kg)**: Relatively normal histoarchitectural features. **E. CPF (52.6 mg/kg) + Vitamin C (100 mg/kg)**: Relatively normal histoarchitectural features

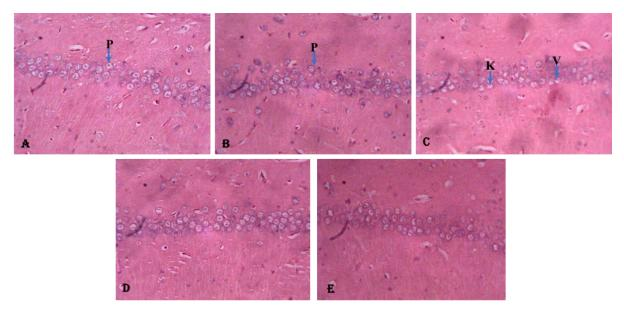

Figure 1: Micrograph of CA1 of Wistar rats

A. Control group (soya oil 2 ml/kg) P: Pyramidal neurons. **B. EEM (200 mg/kg)** P: Pyramidal neurons. **C. CPF (52.6 mg/kg)**: K: Pyknotic neuron; V: Perinuclear vacuolation.

The Journal of Anatomical Sciences 2023 Vol. 14 No. 1

D. CPF (52.6 mg/kg) + EEM (200 mg/kg): Relatively normal histoarchitectural features. E. Group 5 CPF (52.6 mg/kg) + Vitamin C (100 mg/kg): Relatively normal histoarchitectural features.

DISCUSSION

This study assessed the ameliorative properties of ethanol leaf extract of *Moringa oleifera* on the hippocampal regions of Wistar rats exposed to chlorpyrifos-induced neurotoxicity using histological assessment.

Pathological changes have been associated with neurodegeneration in different regions of the brain in animal models resulting from exposure environmental to neurotoxicants^{32,33}. Neurotoxins are chronic common factors for risk neurodegenerative changes, although molecular mechanisms engaged in the pathogenesis of diseases are still indistinct, oxidative stress. excitotoxicity, inflammation and apoptosis have been associated with neurodegenerative diseases including AD, epilepsy and PD in which clinical hallmarks comprise cognitive and motor impairments³⁴.

Exposure to organophosphorus insecticides like CPF can induce both acute toxicity and long-term neurological deficits^{35,36,37}. In this study, neurodegenerative features observed presented as histoarchitectural distortion including chromatolysis, perineuronal vacuolation, pyknotic nuclei and pyknotic necrosis in the hippocampus following CPF treatment are suggestive of CPF-induced neurotoxicity. The findings are in agreement with previous studies.

Kaur *et al.*³⁸ and Mahmoud *et al.*³⁹ reported neurodegeneration in different regions of the brain including a decrease in cell

density, pyknotic, degenerated neuron and, perineuronal vacuolation thereby reflecting chlorpyrifos-induced neurotoxicity. Pyknotic neurons of the pyramidal cells of the hippocampal region (dentate gyrus CA3, CA2 and CA1) of the hippocampus were histoarchitectural distortion observed in the CPF-treated group⁴⁰. Exposure to CPF can induce both acute toxicity and long-term deficits^{35,36,37}. neurological Several mechanisms by which exposure to CPF induces neurotoxicity include inhibition of acetylcholinesterase enzyme (AChE) in synaptic junctions of the nervous system⁴¹ and through the generation of oxidative stress^{15,42}. As a result of acetylcholinesterase enzyme inhibition, acetylcholine accumulated in the synapse causes repeated and uncontrolled stimulation of the postsynaptic axon leading to the death of the animal⁴³. Chlorpyrifos induces oxidative damage through the generation of free radicals that result in oxidative damage, alteration of mitochondrial complex I in neurons and, lipid peroxidation resulting in cytotoxicity and cytoarchitectural distortion⁴². Neurological tissue has a high rate of oxidative metabolism, consuming about 20% of the cardiac output. Since CPF is polyunsaturated fatty acid (PUFAs), the brain is especially vulnerable to oxidative stress^{44,45}.

This study observed mild distortion to relatively normal histoarchitectural features of the hippocampus and dentate gyrus regions treated with CPF and EEM relative to the control is suggestive of ameliorative properties against CPF-induced neurodegenerative changes. The findings in this study are in line with the previous report on the neuroprotective properties of M. oleifera following neuropathological changes associated with environmentallyinduced neurotoxicity. Mahmoud et al.46 reported ethanol leave extract of M. oleifera attenuated neuroinflammation, oxidative stress and apoptosis in the hippocampus and cerebral cortex of the hepatic encephalopathy experimental model. In an earlier study, M. oleifera pre-treatment mitigated sub-chronically exposed CPFinduced oxidative damages in rats. Moringa oleifera alleviated cypermethrin-induced neurotoxicity by reducing mitochondrial dysfunction, apoptotic markers, and increased acetylcholinesterase activity⁴⁷.

Several natural agents, especially of plant origin, have been known to be advantageous in the improvement of xenobiotic-induced neurotoxicity. Moringa oleifera leaves extracts have been reported to have a neuroprotective impact by progressing neuronal survival and neurite outgrowth⁴⁸. The leaves extract had a defensive impact against Alzheimer's disease by adjusting the neuronal monoamine levels and electrical impulses⁴⁹. Furthermore, it was reported that potential neuroprotective another activity is through its, saponins, and flavonoids phytochemicals in the leaves⁵⁰. Giacoppo *et al.*,⁵¹ reported protection against neurodegeneration due to the glucosinolates, which offer protection to neurons from cytotoxicity and oxidative stress through the prevention of reactive oxygen species, DNA crumbling and, membrane rupture.

In conclusion, ethanol leaves extract of *Moringa oleifera* possesses potential neuroprotective properties against chlorpyrifos-triggered neurodegenerative distortion in the hippocampus and dentate gyrus of Wistar rats. This study focused on histoarchitecture following treatments in rats. Thus, the need for further investigation on the efficacy and potentiality of *M. oleifera* leaves using other methodologies of assessment, like neurobehaviour, immunohistochemistry, stereology and molecular studies.

Financial support and sponsorship: Nil.

Conflicts of interest: There are no conflicts of interest.

REFERENCES

- Huang X, Cui H, Duan W. Ecotoxicity of chlorpyrifos to aquatic organisms: A review. Ecotoxicology and Environmental Safety. 2020 Sep 1;200:110731.
- Huang Y, Zhang W, Pang S, Chen J, Bhatt P, Mishra S, Chen S. Insights into the microbial degradation and catalytic mechanisms of chlorpyrifos. Environmental Research. 2021 Mar 1;194:110660..
- Edobor HD, Musa SA, Umana UE, Oderinde GP, Agbon AN. Neuroprotective effect of phoenix dactylifera (date palm) on paraquat triggered cortico-nigral neurotoxicity. The Journal of Neurobehavioral Sciences. 2021 Sep 1;8(3):199.
- 4. Jones DC, Miller GW. The effects of environmental neurotoxicants on the dopaminergic system: A possible role in drug addiction. Biochemical pharmacology. 2008 Sep 1;76(5):569-81.
- 5. Akande MG, Aliu YO, Ambali SF, Ayo JO. Taurine mitigates cognitive

impairment induced by chronic coexposure of male Wistar rats to chlorpyrifos and lead acetate. Environmental toxicology and pharmacology. 2014 Jan 1;37(1):315-25.

- 6. Mehta A, Verma RS, Srivastava N. Chlorpyrifos induced alterations in the levels of hydrogen peroxide, nitrate and nitrite in rat brain and liver. Pesticide biochemistry and physiology. 2009 Jun 1;94(2-3):55-9.
- Mesallam D, Omar A, Abass M, Gawish M. Possible Protective Role of Propolis and Nigella Sativa Oil against the Toxic Effects of Chlorpyrifos on the Liver and Testes of Adult Albino Rats. Ain Shams Journal of Forensic Medicine and Clinical Toxicology. 2016 Jan 1;26(1):16-34.
- Eaton DL, Daroff RB, Autrup H, Bridges J, Buffler P, Costa LG, Coyle J, McKhann G, Mobley WC, Nadel L, Neubert D. Review of the toxicology of chlorpyrifos with an emphasis on human exposure and neurodevelopment. Critical reviews in toxicology. 2008 Jan 1;38(sup2):1-25..
- Rahman HU, Asghar W, Nazir W, Sandhu MA, Ahmed A, Khalid N. A comprehensive review on chlorpyrifos toxicity with special reference to endocrine disruption: Evidence of mechanisms, exposures and mitigation strategies. Science of The Total Environment. 2021 Feb 10;755:142649.
- Hites RA. The rise and fall of chlorpyrifos in the United States. Environmental science & technology. 2021 Jan 23;55(3):1354-8.
- 11. Testai E, Buratti FM, Di Consiglio E.Chlorpyrifos. In: Krieger R, editor.Hayes Handbook of Pesticide

Toxicology. Vancouver: Elsevier Inc.; 2010. p. 1506-1525.

- 12. Oruç EÖ. Oxidative stress, steroid hormone concentrations and acetylcholinesterase activity in Oreochromis niloticus exposed to chlorpyrifos. Pesticide biochemistry and physiology. 2010 Mar 1;96(3):160-6.
- 13. Ojha A, Yaduvanshi SK, Srivastava N. Effect of combined exposure of commonly used organophosphate pesticides on lipid peroxidation and antioxidant enzymes in rat tissues. Pesticide biochemistry and physiology. 2011 Feb 1;99(2):148-56.
- 14. Ojha A, Yaduvanshi SK, Srivastava N. Effect of combined exposure of commonly used organophosphate pesticides on lipid peroxidation and antioxidant enzymes in rat tissues. Pesticide biochemistry and physiology. 2011 Feb 1;99(2):148-56.
- 15. Onimisi BO, Zagga AD, Okolo RU, Abubakar MS, Usman Z, Akor J, Idris SB. Moringa oleifera Ameliorates Chlorpyrifos Induced Oxidative Stress in Male Wistar Rats. Indian Journal of Forensic Medicine & Toxicology. 2022 Oct 10;16(4):357-63.
- 16. Khan K, Ismail AA, Rasoul GA, Bonner MR, Lasarev MR, Hendy O, Al-Batanony M, Crane AL, Singleton ST, Olson JR, Rohlman DS. Longitudinal assessment of chlorpyrifos exposure and self-reported neurological symptoms in adolescent pesticide applicators. BMJ open. 2014 Mar 1;4(3):e004177.
- Terry AV, Stone JD, Buccafusco JJ, Sickles DW, Sood A, Prendergast MA. Repeated exposures to subthreshold doses of chlorpyrifos in rats: hippocampal damage, impaired axonal transport, and deficits in spatial learning.

Journal of Pharmacology and Experimental Therapeutics. 2003 Apr 1;305(1):375-84.

- 18. Wang T, Zhao L, Liu M, Xie F, Ma X, Zhao P, Liu Y, Li J, Wang M, Yang Z, Zhang Y. Oral intake of hydrogen-rich water ameliorated chlorpyrifos-induced neurotoxicity in rats. Toxicology and applied pharmacology. 2014 Oct 1;280(1):169-76.
- 19. Seth E, Chopra M. Neuroprotective efficacy of berberine following developmental exposure to chlorpyrifos in F1 generation of Wistar rats: Apoptosis-autophagy interplay. Science of The Total Environment. 2022 Aug 15;834:155292.
- 20. Eronat K, Sağır D. Protective effects of curcumin and Ganoderma lucidum on hippocampal damage caused by the organophosphate insecticide chlorpyrifos in the developing rat brain: Stereological, histopathological and immunohistochemical study. Acta Histochemica. 2020 Oct 1;122(7):151621.
- 21. Aboubakr M, Elshafae SM, Abdelhiee EY, Fadl SE, Soliman A, Abdelkader A, Abdel-Daim MM, Bayoumi KA, Baty RS, Elgendy E, Elalfy A. Antioxidant and anti-inflammatory potential of thymoquinone and lycopene mitigate the chlorpyrifos-induced toxic neuropathy. Pharmaceuticals. 2021 Sep 20;14(9):940.
- 22. Seth E, Chopra M. Neuroprotective efficacy of berberine following developmental exposure to chlorpyrifos in F1 generation of Wistar rats: Apoptosis-autophagy interplay. Science of The Total Environment. 2022 Aug 15;834:155292.

- 23. Stella F, Cerasti E, Si B, Jezek K, Treves A. Self-organization of multiple spatial and context memories in the hippocampus. Neuroscience & Biobehavioral Reviews. 2012 Aug 1;36(7):1609-25.
- 24. Koehl M, Abrous DN. A new chapter in the field of memory: adult hippocampal neurogenesis. European Journal of Neuroscience. 2011 Mar;33(6):1101-14.
- 25. Anand KS, Dhikav V. Hippocampus in health and disease: An overview. Annals of Indian Academy of Neurology. 2012 Oct;15(4):239.
- 26. Gilbert PE, Brushfield AM. The role of the CA3 hippocampal subregion in spatial memory: a process oriented behavioral assessment. Progress in Neuro-Psychopharmacology and Biological Psychiatry. 2009 Aug 1;33(5):774-81.
- 27. Rockwood JL, Anderson BG, Casamatta DA. Potential uses of Moringa oleifera and an examination of antibiotic efficacy conferred by M. oleifera seed and leaf extracts using crude extraction techniques available to underserved indigenous populations. International Journal of Phytotherapy Research. 2013 Jan;3(2):61-71.
- 28. Kirisattayakul W, Wattanathorn J, Tong-Un T, Muchimapura S, Wannanon P, Jittiwat J. Cerebroprotective effect of Moringa oleifera against focal ischemic stroke induced by middle cerebral artery occlusion. Oxidative medicine and cellular longevity. 2013 Dec 3;2013.
- 29. Gopalakrishnan L, Doriya K, Kumar DS. Moringa oleifera: A review on nutritive importance and its medicinal application. Food science and human wellness. 2016 Jun 1;5(2):49-56.

- 30. Siddhuraju P, Becker K. Nutritional and antinutritional composition, in vitro amino acid availability, starch digestibility and predicted glycemic index of differentially processed mucuna beans (Mucuna pruriens var. utilis): an under-utilised legume. Food chemistry. 2005 Jun 1;91(2):275-86.
- 31. Kurdi MS, Theerth KA, Deva RS. Ketamine: current applications in anesthesia, pain, and critical care. Anesthesia, essays and researches. 2014 Sep;8(3):283.
- 32. Henry R, Agbon AN, Yakubu U, Simon D, Shuaib YM, Sule H, Mahdi O. Neurobehavioral and microscopic assessments of methanol fruit extract of Phoenix dactylifera on lead acetate-induced cerebellar changes in Wistar rats. J Anat Sci. 2021;12:95-108
- 33. Eze SM, Musa AS, Umana UE, Sadeeq AA, Agbon AN, Peter AS. Evaluation of the effects of water melon seed oil (Citrullus lanatus) on cadmium induced cerebral toxicity in male Wistar rats. J Anat Sci. 2021;12(2):59-68.
- 34. Khalatbary AR, Ghaffari E, Mohammadnegad B. Protective role of oleuropein against acute deltamethrininduced neurotoxicity in rat brain. Iranian Biomedical Journal. 2015 Oct;19(4):247.
- 35. Roy TS, Sharma V, Seidler FJ, Slotkin TA. Quantitative morphological assessment reveals neuronal and glial deficits in hippocampus after a brief subtoxic exposure to chlorpyrifos in neonatal rats. Developmental brain research. 2005 Mar 22;155(1):71-80.
- 36. Slotkin TA, Ryde IT, Levin ED, SeidlerFJ. Developmental neurotoxicity of low dose diazinon exposure of neonatal rats: effects on serotonin systems in

adolescence and adulthood. Brain research bulletin. 2008 Mar 28;75(5):640-7.

- 37. Rush T, Liu XQ, Hjelmhaug J, Lobner D. Mechanisms of chlorpyrifos and diazinon induced neurotoxicity in cortical culture. Neuroscience. 2010 Mar 31;166(3):899-906.
- 38. Kaur S, Singla N, Dhawan DK. Neuroprotective potential of quercetin during chlorpyrifos induced neurotoxicity in rats. Drug and chemical toxicology. 2019 Mar 4;42(2):220-30.
- 39. Mahmoud SM, Abdel Moneim AE, Qayed MM, El-Yamany NA. Potential role of N-acetylcysteine on chlorpyrifosinduced neurotoxicity in rats. Environmental Science and Pollution Research. 2019 Jul 1;26:20731-41.
- 40. Latuszynska J, Luty S, Raszewski G, Przebirowska D, Tokarska-Rodak M. Neurotoxic effect of dermally applied chlorpyrifos and cypermethrin. Reversibility of changes. Ann Agric Environ Med. 2003;10(2):237-242.
- 41. Solomon KR, Williams WM, Mackay D, Purdy J, Giddings JM, Giesy JP. Properties and uses of chlorpyrifos in the United States. Ecological risk assessment for chlorpyrifos in terrestrial and aquatic systems in the United States. 2014:13-34.
- 42. Elsharkawy EE, Yahia D, El-Nisr NA. Sub-chronic exposure to chlorpyrifos induces hematological, metabolic disorders and oxidative stress in rat: attenuation by glutathione. Environmental toxicology and pharmacology. 2013 Mar 1;35(2):218-27.
- 43. Timchalk C. Organophosphorus insecticide pharmacokinetics. InHayes'

Handbook of Pesticide Toxicology 2010 Jan 1 (pp. 1409-1433). Academic Press.

- 44. Dominah GA, McMinimy RA, Kallon S, Kwakye GF. Acute exposure to chlorpyrifos caused NADPH oxidase mediated oxidative stress and neurotoxicity in a striatal cell model of Huntington's disease. Neurotoxicology. 2017 May 1;60:54-69.
- 45. Abdelghany EM, Amira EA, Hassan H. Beneficial effect of quercetin against dimethoate induced cerebellar cortex injury in adult male albino rat: histological and immunohistochemical study. The Medical Journal of Cairo University. 2019 Dec 1;87(December):5121-34.
- 46. Mahmoud MS, El-Kott AF, AlGwaiz HI, Fathy SM. Protective effect of Moringa oleifera Lam. leaf extract against oxidative stress, inflammation, depression, and apoptosis in a mouse model of hepatic encephalopathy. Environmental Science and Pollution Research. 2022 Nov;29(55):83783-96.
- 47. Muhammed RE, El-Desouky MA, Abo-Seda SB, Nahas AA, Elhakim HK, Alkhalaf MI. The protecting role of Moringa oleifera in cypermethrin-

induced mitochondrial dysfunction and apoptotic events in rats brain. Journal of King Saud University-Science. 2020 Sep 1;32(6):2717-22.

- 48. Hannan MA, Kang JY, Mohibbullah MD, Hong YK, Lee H, Choi JS, Choi IS, Moon IS. Moringa oleifera with promising neuronal survival and neurite outgrowth promoting potentials. Journal of ethnopharmacology. 2014 Feb 27;152(1):142-50.
- 49. Ganguly R, Guha D. Alteration of brain monoamines & EEG wave pattern in rat model of Alzheimer's disease & protection by Moringa oleifera. Indian Journal of medical research. 2008 Dec 1;128(6):744-51.
- 50. Bakre AG, Aderibigbe AO, Ademowo OG. Studies on neuropharmacological profile of ethanol extract of Moringa oleifera leaves in mice. Journal of ethnopharmacology. 2013 Oct 7;149(3):783-9.
- 51. Giacoppo S, Galuppo M, Montaut S, Iori R, Rollin P, Bramanti P, Mazzon E. An overview on neuroprotective effects of isothiocyanates for the treatment of neurodegenerative diseases. Fitoterapia. 2015 Oct 1;106:12-21.